SYED AHMEDPASHA 26/02/2024 17:18:58

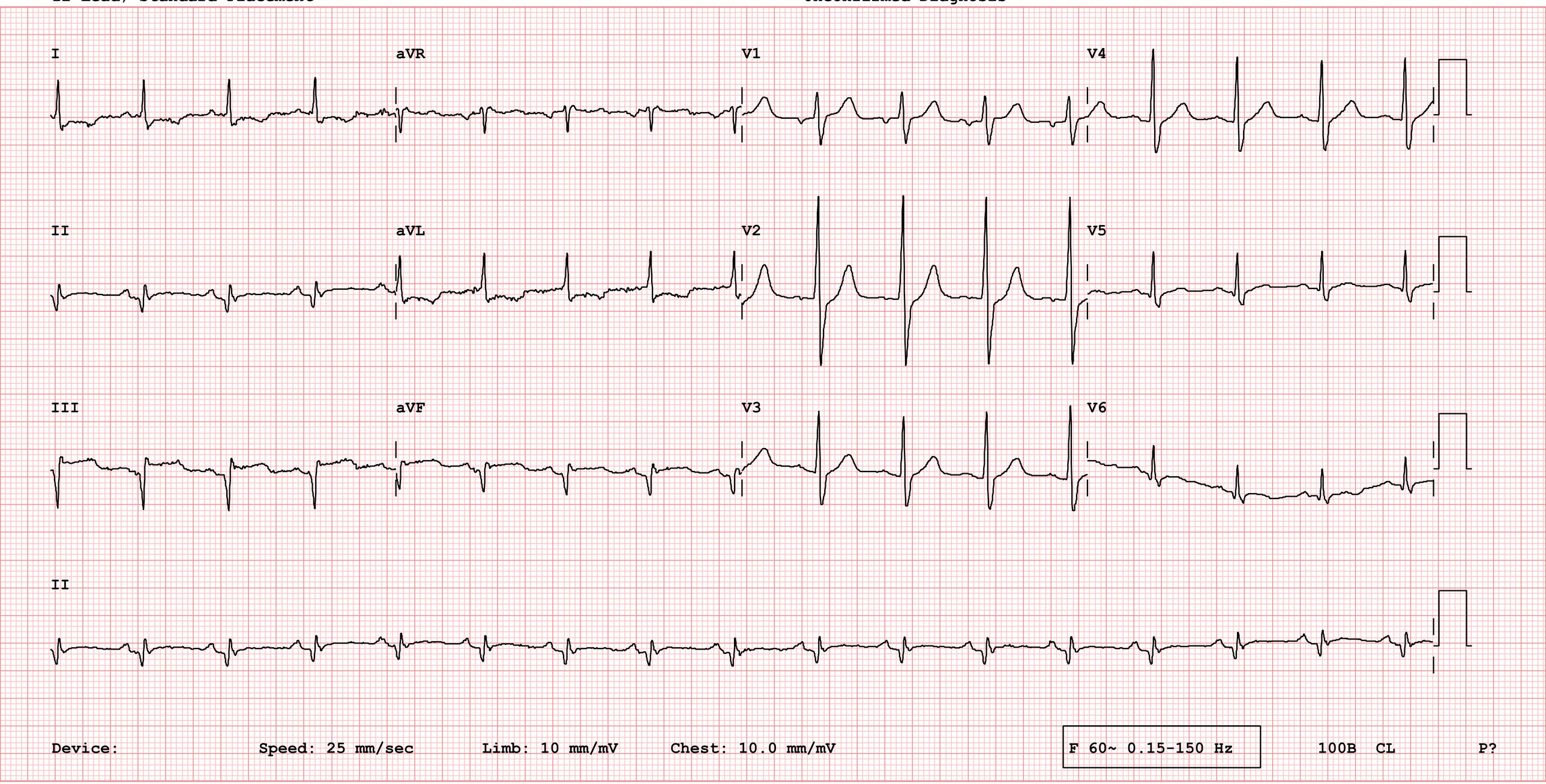
33 Years Male SRINIVASA HEART CENTRE,HNK,WGL.

Rate	98	. SINUS RHYTHM.....normal P axis, V-rate 50- 99
RR	612	. CONSIDER RIGHT VENTRICULAR HYPERTROPHY.....large R or R' V1/V2
PR	150	. INFERIOR INFARCT, ACUTE (RCA).....ST>0.10mV in III > II
QRSD	104	. PROBABLE RV INVOLVEMENT, SUGGEST RECORDING RIGHT PRECORDIAL LEADS
QT	346	. BASELINE WANDER IN LEAD(S) V5,V6
QTcB	442	
QTcF	408	
--AXIS--		
P	62	
QRS	-55	
T	120	

- ABNORMAL ECG -

>>> Acute MI <<<

12 Lead; Standard Placement Unconfirmed Diagnosis



Device: Speed: 25 mm/sec Limb: 10 mm/mV Chest: 10.0 mm/mV F 60~ 0.15-150 Hz 100B CL P?